

Rosey (14280) 09-07-12



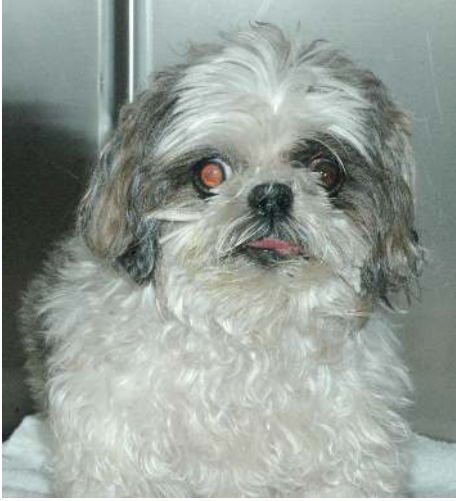

Rosey



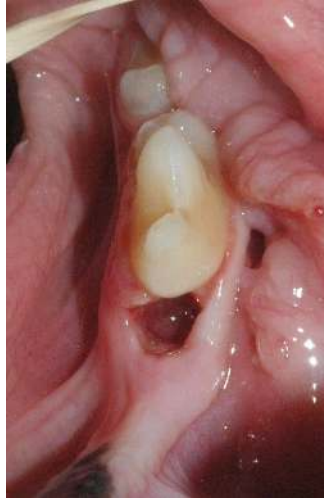

Fractured left mandible



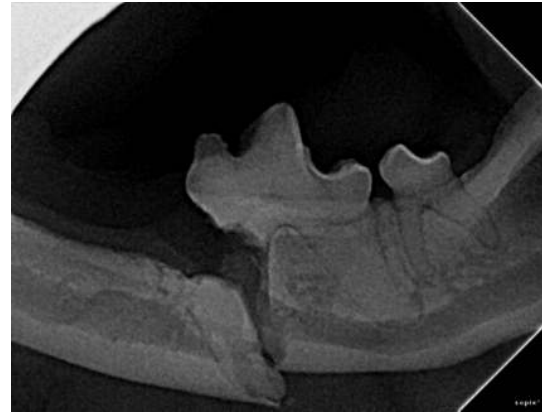

X-ray of
Fractured left mandible



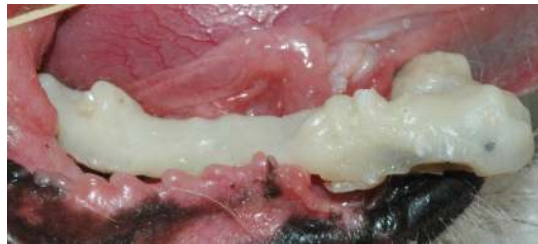

Mandibular stabilization



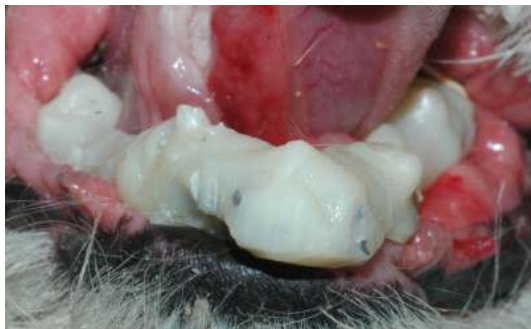

Mandibular stabilization



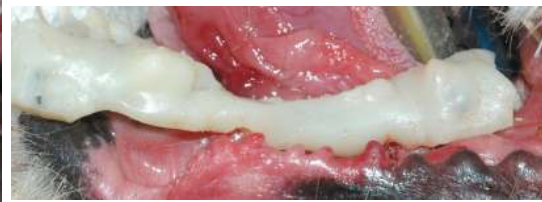

Mandibular stabilization



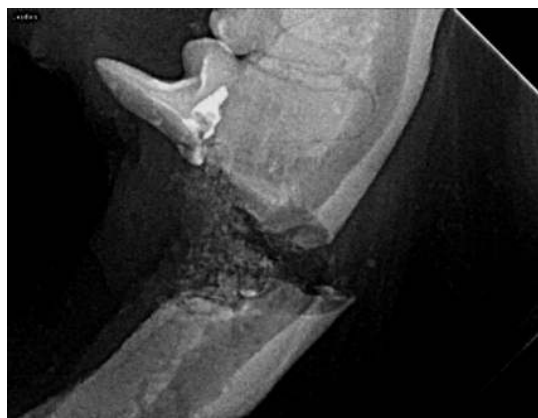

X-ray
After hemisection, vital pulpotomy and osteoallo...



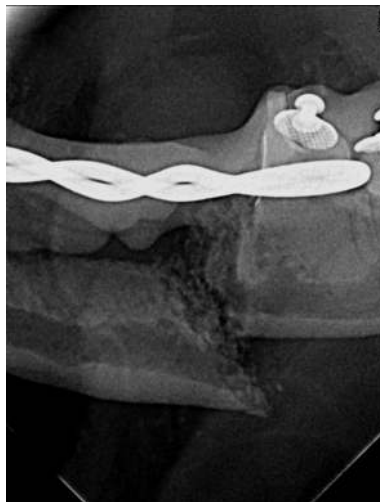

X-ray of
mandibular stabilization



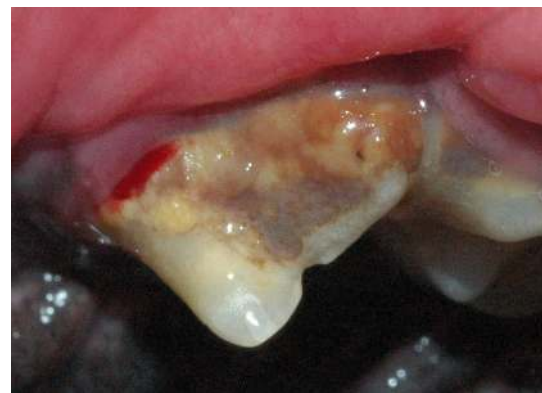

Before teeth cleaning

Rosey (14280) 09-07-12



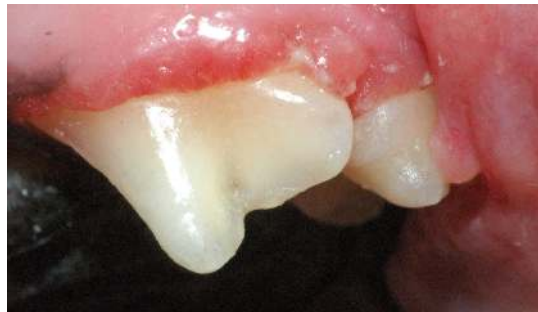

After teeth cleaning



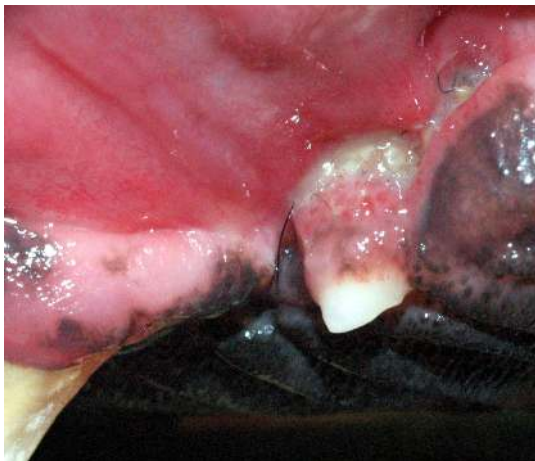

Right maxillary premolar



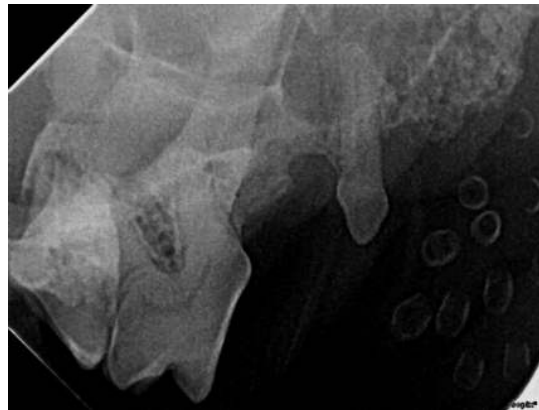

X-ray of
Right maxillary premolar



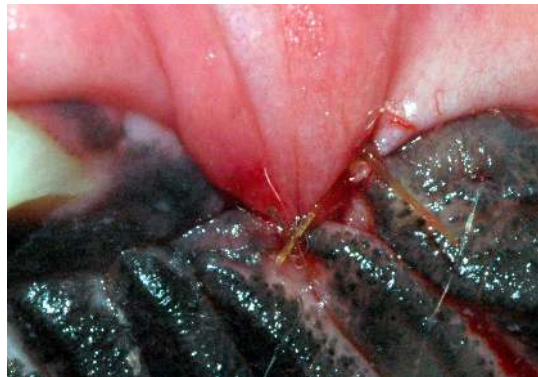

After extraction



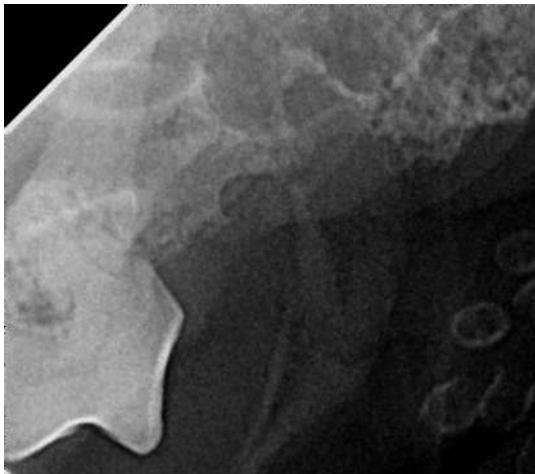

X-ray of
Extraction site



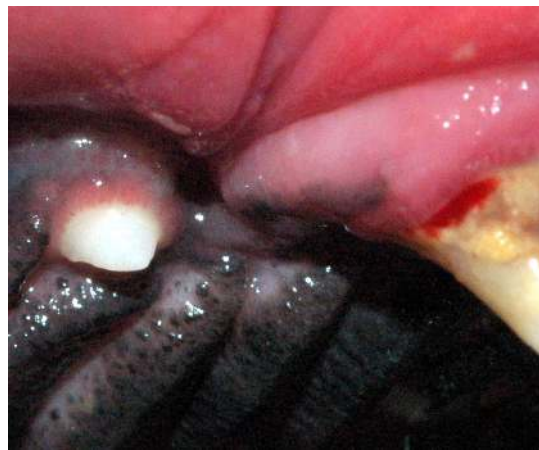

Left maxillary premolar



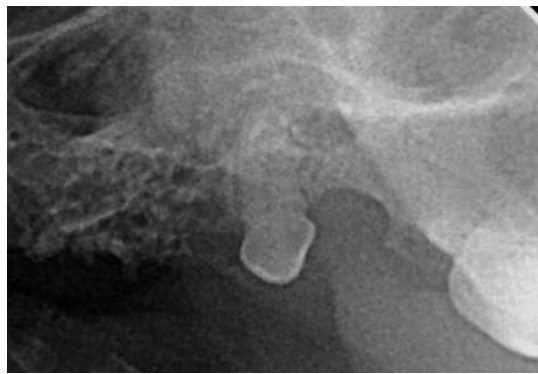

X-ray of
Left maxillary premolar



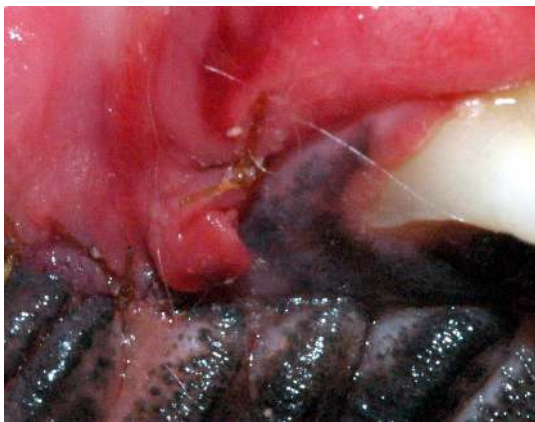

After extraction



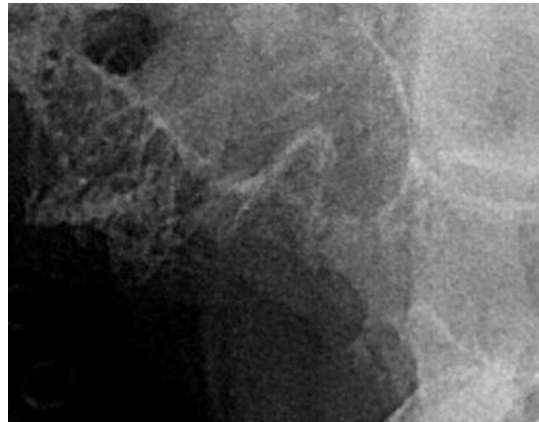

X-ray of
Extraction site

Rosey (14280) 09-07-12



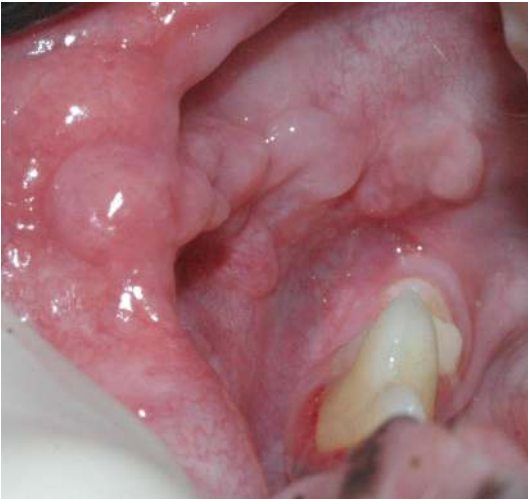

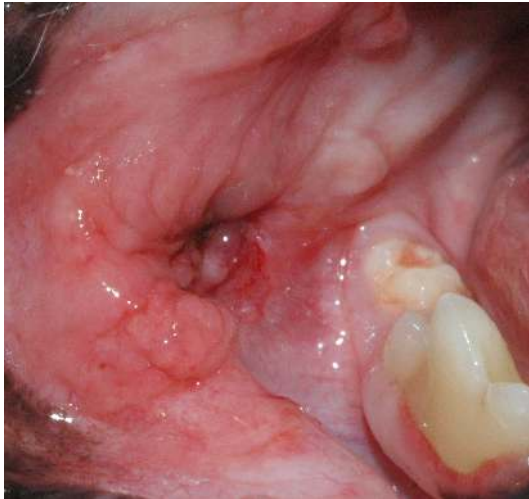

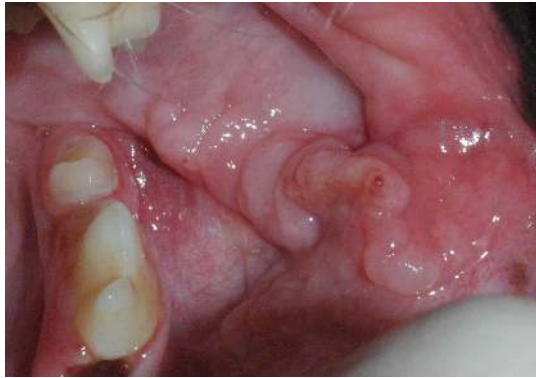

Right gum chewing lesion

After laser

Left gum chewing lesions



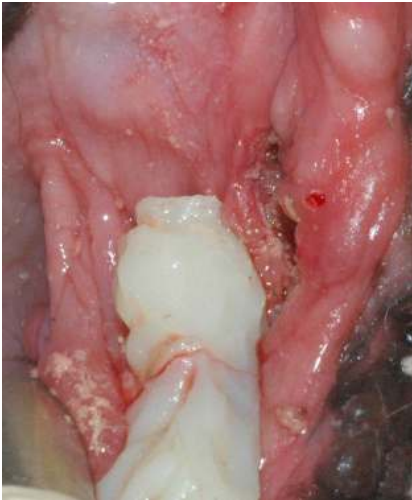

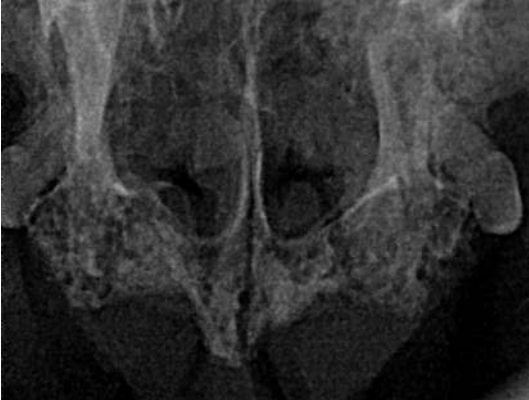

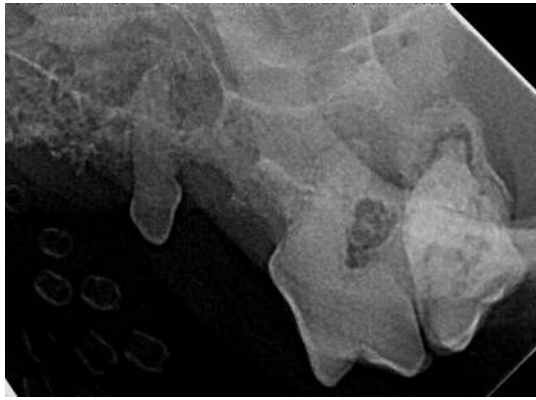

After laser



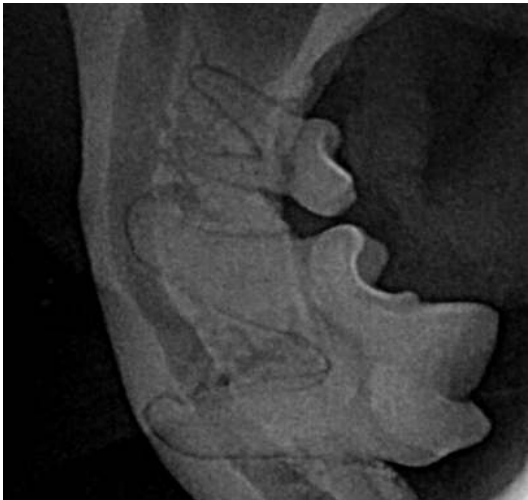

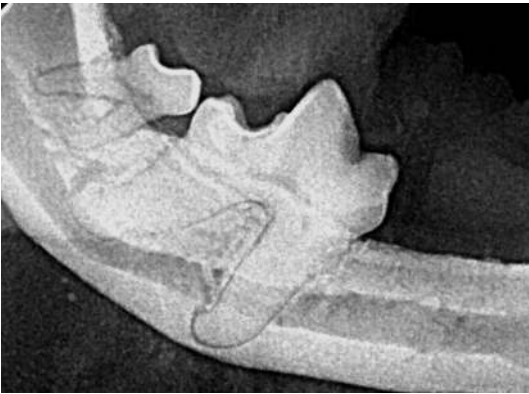

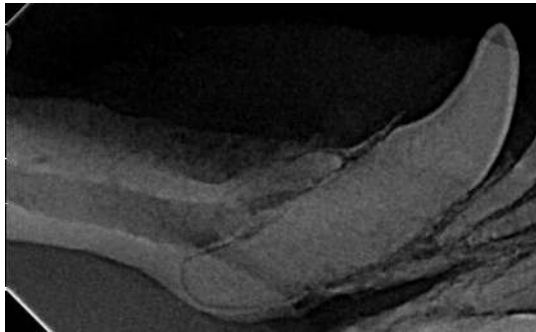

Rosey (14280) 09-07-12



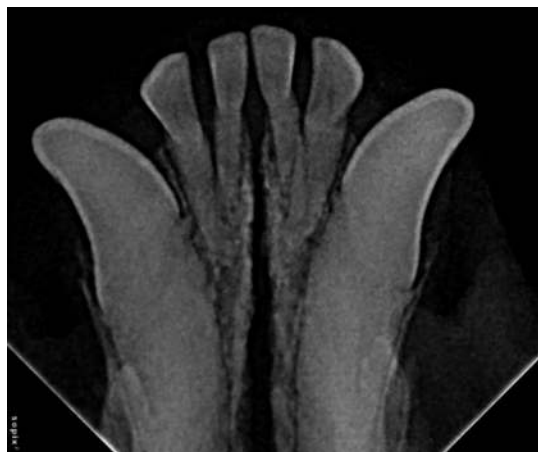

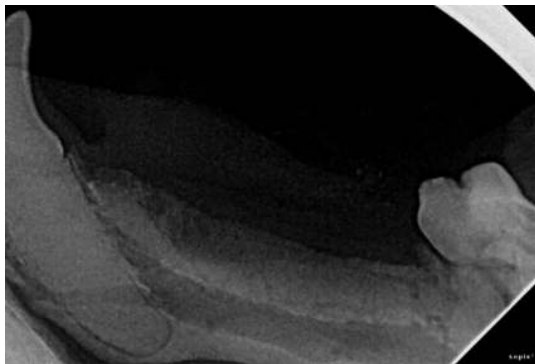

All Pets Dental